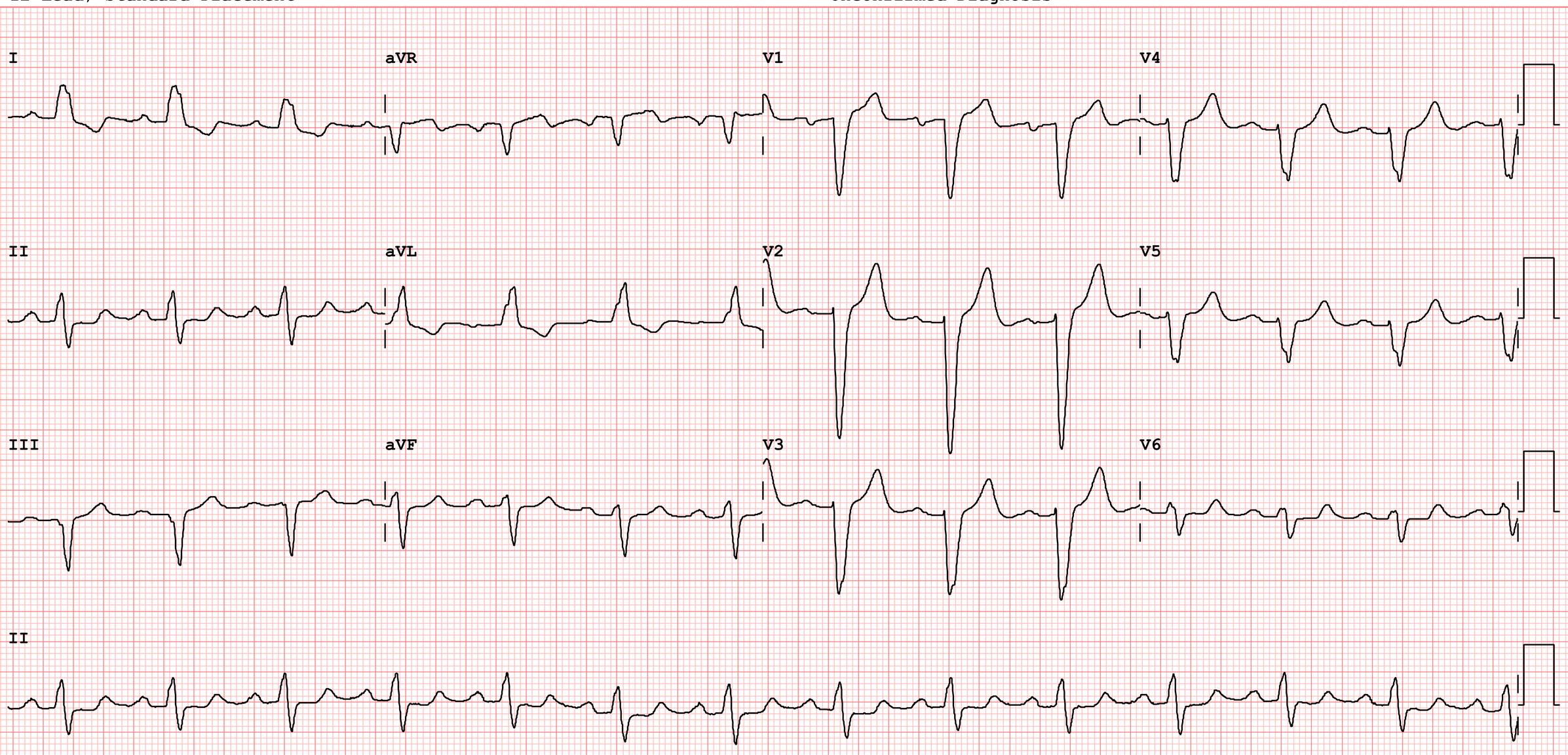
PANUGANTI VISHWANADAM 16/08/2022 11:14:34

81 Years Male SRINIVASA HEART CENTRE,HNK,WGL.

Rate	82	. SINUS RHYTHM	normal P axis, V-rate 50- 99
RR	732	. PROBABLE LEFT ATRIAL ENLARGEMENT	P >50mS, <-0.10mV V1
PR	206	. LEFT BUNDLE BRANCH BLOCK	QRSd>120, broad/notched R
QRSD	142		
QT	421		
QTcB	492		
QTcF	467		
--AXIS--			
P	57		
QRS	-28		
T	131		

- ABNORMAL ECG -

12 Lead; Standard Placement Unconfirmed Diagnosis



Device: Speed: 25 mm/sec Limb: 10 mm/mV Chest: 10.0 mm/mV F 60~ 0.15-150 Hz 100B CL? P?